



cerabone® plus

NATURAL BOVINE BONE SUBSTITUTE MATERIAL WITH HYALURONATE



cerabone®

Human-like bone structure

Rough, hydrophilic surfac

Ultimate volume stabilit

1200°C maximum safet

100% pure natural bone minera



The purest volume stable **BOVINE BONE GRAFT.**

1200TRUST.com



Biofunctionalization through Hyaluronic acid

Exceptional liquid binding capacity

Produced naturally in the body

Immunomodulatory activities¹

Proliferation of fibroblasts²

Collagen production³

Promotes blood vessel formation and early soft tissue healing^{4,5}



Hyaluronic acid has been shown to enhance the proliferative, migratory and wound healing properties of cell types involved in soft tissue wound healing thus pointing to its potential indication in oral reconstructive procedures

PROF. DR. ANTON SCULEAN

1 Stern et al. (2006) Eur J Cell Biol. 85(8):699-715. 2 Greco et al. (1998) J Cell Physiol. 177(3):465-473. 3 Rooney et al. (1993) J. Cell Sci. 105, 213–218. ! Sattar et al. (1994) J. Invest. Dermatol. 103, 576-579. 5 King et al. (1991) Surgery, 109(1):76-84.



...capable to incorporate a liquid volume 1000 times larger than the molecule itself



cerabone®

cerabone® plus combines the established **bovine bone grafting**material cerabone® with the well-known properties of hyaluronic acid.

Thanks to the pronounced liquid binding capacities of hyaluronate, cerabone® plus forms a sticky bone material upon hydration that **provides unique application comfort** by allowing both easy uptake and delivery to the site of application.

STICKY BONE OUT OF THE BLISTER

WITH **HYALURONATE**



State-of-the-art biotechnological fermentation

processes are employed for the production of the recombinant sodium hyaluronate used in cerabone® plus.

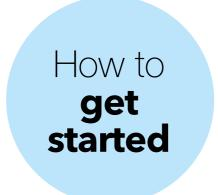



Application

approx. 0.5 ml saline solution per 1.0 ml cerabone® plus

cerabone® plus requires hydration before use which can conveniently be performed in the provided blister.

Optimal consistency can be tailored to the specific needs by adjustment of liquid volume. E.g. adding slightly less liquid results in a more stable consistency, while adding more liquid enables better dispersion.

Quick Guide Hydration of cerabone® plus



Application in daily clinical use

INDICATIONS:

Implantology, Periodontology, Oral- and CMF Surgery

- Horizontal and vertical augmentation
- Peri-implant defects
- Periodontal intrabony defects
- Socket and ridge preservation
- Sinus lift
- Furcation defects (class I and II)

RECOMMENDATIONS:

If the product appears dry following hydration and no connected mass has formed, additional saline solution can be added dropwise and mixed with the product until the desired texture is obtained. On the other hand, insufficient or excessive amount of liquid can result in a failure to form the described texture or a loss thereof. Likewise, excessive liquid at the augmentation site, i.e. in case of profuse bleeding in sinus floor- or socket augmentation, may reduce the handling of the bone graft during application and its adaptation to the defect. Intra-operatively, cerabone® plus performs optimally when bleeding at the defect site can be controlled, as in the case of well visible defects, e.g. in lateral augmentation.

SPECIFICATIONS:

cerabone® plus*

ArtNo.	cerabone® Particle Size	Content
1810 1811	0.5 – 1.0 mm 0.5 – 1.0 mm	1 x 0.5 m
1820 1821	1.0 – 2.0 mm 1.0 – 2.0 mm	1 x 0.5 m

* Please contact your local distributor to check for availability in your country

PROPERTIES + BENEFITS Osteoconductivity and volume stability of cerabone® **plus** proven properties of hyaluronate - Sticky and malleable following hydration - Efficient defect filling and time-saving application - Easy defect contouring - Minimized displacement of single granules during application



- Add liquid carefully dropwise if it is not possible to measure the volume for hydration
- Remove excess liquid from the defect site prior to the application
- Preferably use in self-containing defects
- Fixate the graft with a barrier membrane



It's amazing how fast the cerabone® plus is prepared (much quicker than any other sticky bone) and how well it performs in the mouth.

DR. ANDONI JONES

CLINICAL CASE BY Dr. Serhat Aslan, Izmir, Turkey

REGENERATION OF AN INTRABONY DEFECT WITH CERABONE® PLUS AND JASON® MEMBRANE

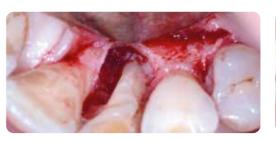



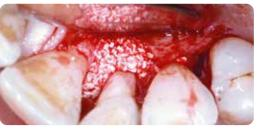

Defect augmented with cerabone® plus

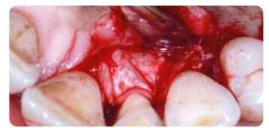



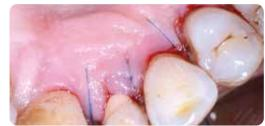

Primary wound closure

CLINICAL CASE BY Dr. Andoni Jones, Dublin, Ireland

CERABONE® PLUS FOR BONE AUGMENTATION AND SOFT TISSUE SUPPORT IN THE AESTHETIC ZONE

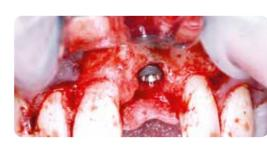

Implant in place with missing bone at the buccal aspect

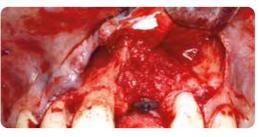

Augmentation with autologous bone chips

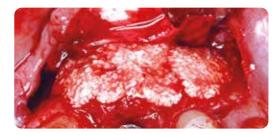

Volume augmentation with cerabone® plus; Jason® membrane in place for covering

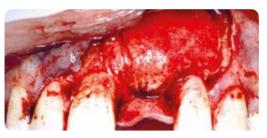

Jason® membrane pulled over the augmentation site to completely cover and stabilize the graft

12

CLINICAL CASE BY Dr. Viktor Kalenchuk, Chernivtsi, Ukraine

PERI-IMPLANT BONE AUGMENTATION WITH CERABONE® PLUS AND JASON® MEMBRANE

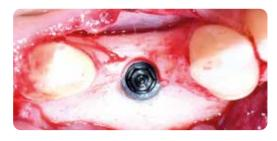

Situation after implant placement with horizontal bone deficiency

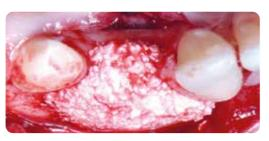

Bone augmentation with cerabone® plus

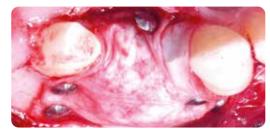

Covering and fixation of the bone graft using Jason® membrane

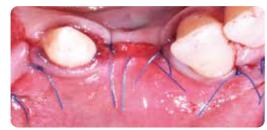

CLINICAL CASE BY Dr. Michael Norton, London, UK

CERABONE® PLUS FOR BONE AUGMENTATION OF A PERI-IMPLANTITIS-AFFECTED SITE

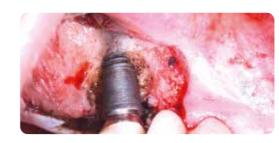

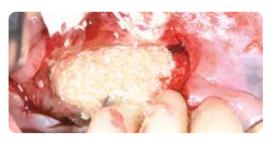

Bone augmentation with cerabone® plus, hydrated with tetracycline

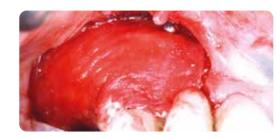

Covering with Jason® membrane tightly adapted to the augmentation site

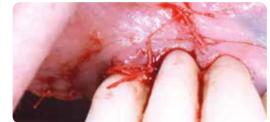

Primary wound closure

CLINICAL CASE BY Dr. Laura Maestre, Valladolid, Spain

FENESTRATION DEFECT TREATED WITH CERABONE® PLUS AND JASON® MEMBRANE

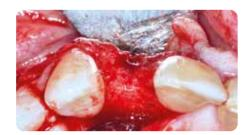

Bone defect visible at the buccal aspect

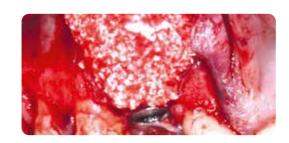

Bone augmentation with cerabone® plus after application of autologous bone chips on the exposed implant

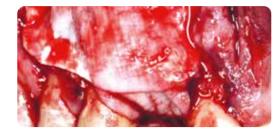

Covering of the augmentation site using Jason® membrane

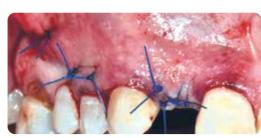

CLINICAL CASE BY Dr. László Párkányi, Szeged, Hungary

HORIZONTAL BONE AUGMENTATION USING CERABONE® PLUS AND JASON® MEMBRANE

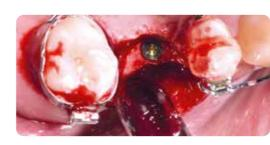

Implant in place with reduced bone volume at the buccal aspect

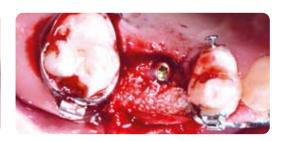

Augmentation with cerabone® plus

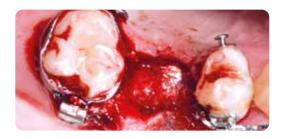

Augmentation site covered with Jason® membrane

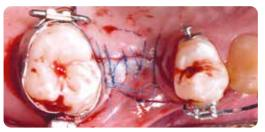

Primary wound closure

CLINICAL APPLICATION OF CERABONE® PLUS

CLINICAL CASE BY Dr. Stuardo Valenzuela, Coquimbo, Chile

PERI-IMPLANT BONE AUGMENTATION WITH CERABONE® PLUS AND JASON® MEMBRANE

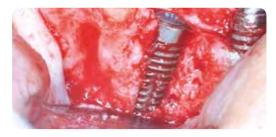

Placed implant with bone dehiscence

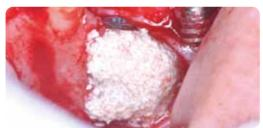

Bone augmentation using cerabone® plus

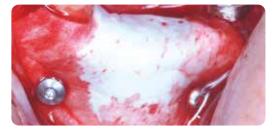

Augmentation site covered with Jason® membrane

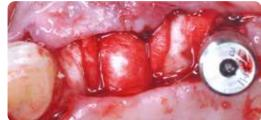

Situation before suturing and flap closure

CLINICAL CASE BY Dr. Javier Sanz Esporrin, Madrid, Spain

REGENERATION OF AN INTRABONY DEFECT WITH CERABONE® PLUS

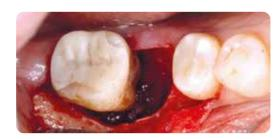

Deep intrabony defect mesially of tooth 47

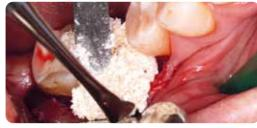

Application of cerabone® plus

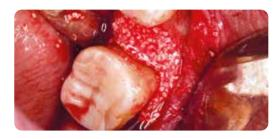

Bone defect filled with cerabone® plus, which was subsequently covered with a collagen membrane

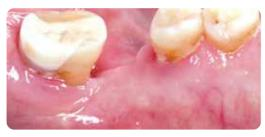

Healing two months post-operative

CLINICAL CASE BY Dr. Rafael Block Veras, Berlin, Germany

IMMEDIATE IMPLANT PLACEMENT AND PERI-IMPLANT BONE AUGMENTATION WITH CERABONE® PLUS

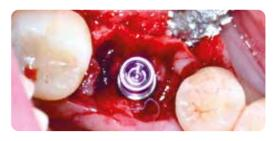

Implant in place; Jason® membrane applied prior to bone grafting

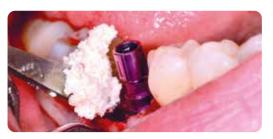

Easy transfer of cerabone® plus to the augmentation site

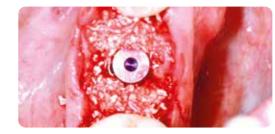

Peri-implant missing bone augmented with cerabone® plus

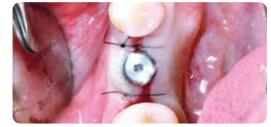

Insertion of the healing cap and suturing

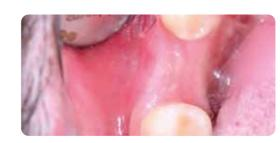

Healing three months post-operative before implant exposure

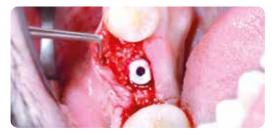

Re-entry three months post-operative



Very comfortable to use and to apply intraoperatively.

DR. RAFAEL BLOCK VERAS

botiss.com







Innovation. Regeneration. Aesthetics.

soft tissue

botiss biomaterials GmbH Hauptstr. 28 15806 Zossen / Germany

education

Tel.: +49 33769 / 88 41 985 Fax: +49 33769 / 88 41 986

hard tissue

www.botiss.com facebook: botissdental instagram: botiss_dental